Kahoot

Cell Morphology March 2025

Questions (10)



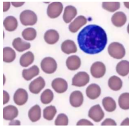

Quiz

What is it ? ^



Monocyte



Lymphocyte



Atypical Lymphocyte



NRBC



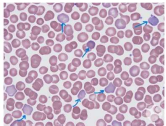

Quiz

What is it ? ^



Echinocyte



Polychromasia



NRBC



Bite cell



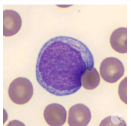

Quiz

What is it ? ^



Monocyte



Blast cell

Myeloblast



Promyelocyte





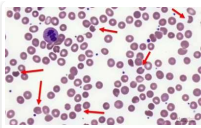

Quiz

What is it ? ^

☐ Bite cell

✓

☐ Schistocyte

✗

☐ Spherocyte

✗

☐ Target cell

✗



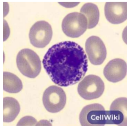

Quiz

What is it ? ^

☐ Neutrophil

✗

☐ Basophil

✓

☐ Neutrophil with Toxic granule

✗

☐ Atypical Lymphocyte

✗



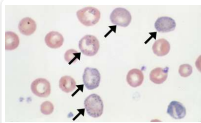

Quiz

What is it ? ^

☐ Pappenheimer bodies

✗

☐ Howell -Jolly Bodies

✗

☐ NRBC

✗

☐ Basophilic stippling

✓



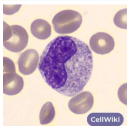

Quiz

What is it ? ^

☐ Promyelocyte

✗

☐ Lymphocyte

✗

☐ Atypical Lymphocyte

✗

☐ Metamyelocyte

✓



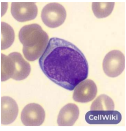

Quiz

What is it ? ^

- | | | |
|----------------------------------|---------------------|---|
| ☐ | Lymphocyte | ✗ |
| ☒ | Blast cell | ✓ |
| ☐ | Myelocyte | ✗ |
| ☐ | Atypical Lymphocyte | ✗ |



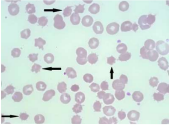

Quiz

What is it ? ^

- | | | |
|--------------------------|--------------|---|
| ☐ | Acanthocyte | ✓ |
| ☐ | Bite Cell | ✗ |
| ☐ | Blister cell | ✗ |
| ☐ | Echinocyte | ✗ |



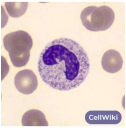

Quiz

What is it ? ^

- | | | |
|----------------------------------|---------------------------|---|
| ☐ | Neutrophil | ✗ |
| ☒ | Band form | ✓ |
| ☐ | Metamyelocyte | ✗ |
| ☐ | Hypersegmented Neutrophil | ✗ |

Details

Max. 10 players. [Upgrade for more](#)

Updated 1 week ago • Visibility: Public